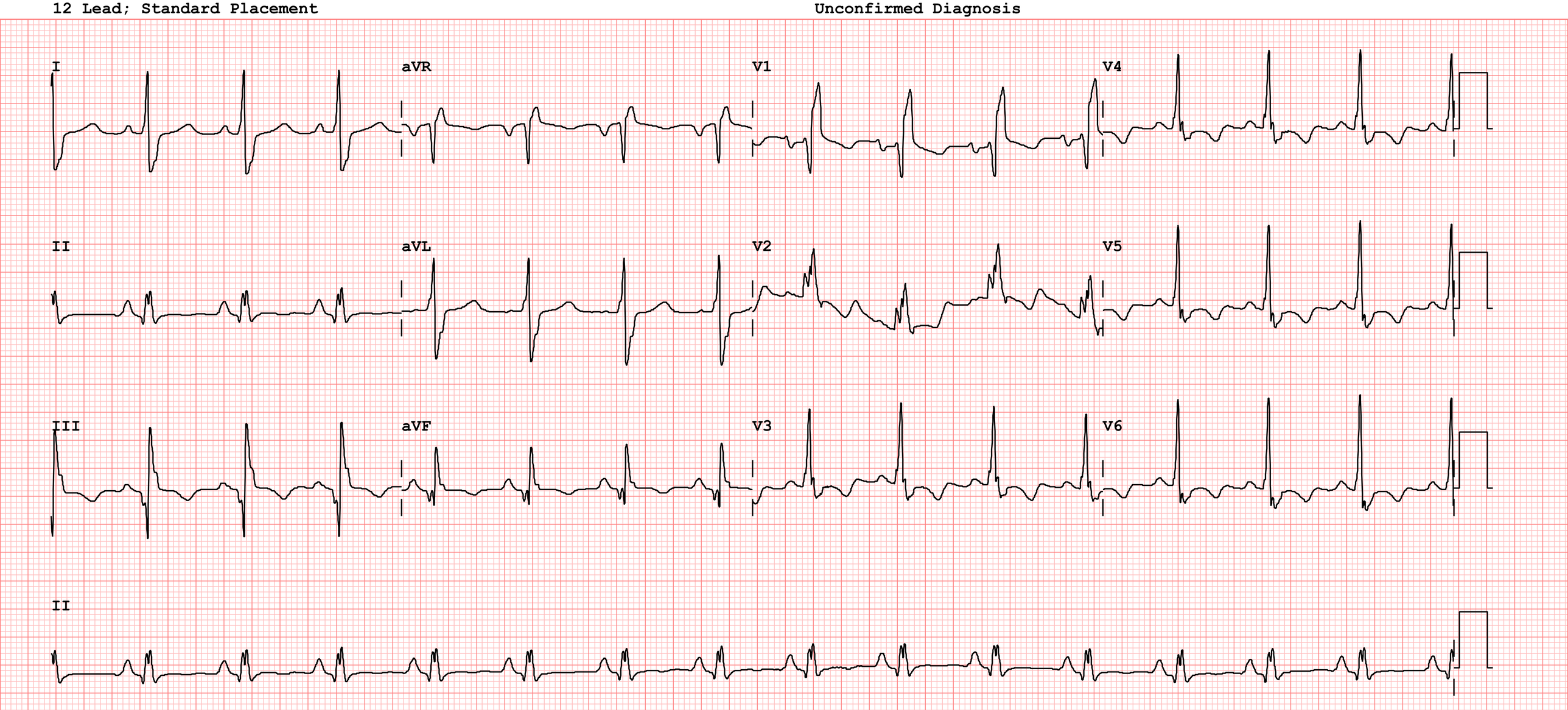
BODAKUNTA SHANKAR 01/08/2024 10:53:19

48 Years Male SRINIVASA HEART CENTRE,HNK,WGL.

Rate	90	. SINUS RHYTHM.....normal P axis, V-rate 50- 99
RR	667	. LAE, CONSIDER BIATRIAL ENLARGEMENT.....P>80mS <-.15mV V1&>.25mV limb lds
PR	151	. RIGHT BUNDLE BRANCH BLOCK.....QRSd>120, terminal axis(90,270)
QRSD	150	. INFERIOR INFARCT, AGE INDETERMINATE.....Q>35mS, T neg, II III aVF
QT	423	. ABNRM T, CONSIDER ISCHEMIA, ANTEROLATERAL LDS.....T <-0.20mV, I aVL V2-V6
QTcB	518	
QTcF	484	
--AXIS--		
P	56	
QRS	57	
T	-24	

- ABNORMAL ECG -

12 Lead; Standard Placement Unconfirmed Diagnosis



Device: Speed: 25 mm/sec Limb: 10 mm/mV Chest: 10.0 mm/mV F 60~ 0.15-150 Hz 100B CL P?